

Patient Name	Master. MISIM KHAN	Client Name	Vedic Hospital,	Specimen Received	17/08/2018
Age/Sex	11/M		Gurgaon	Specimen Type	Tissue
Patient ID	011808170086	Client Code	MolQ1492CM	Collection Date	17/08/2018
Specimen ID	MOLQ/B-856-18	Ref. Doctor		Report Date	18/08/2018

SURGICAL PATHOLOGY REPORT

DIVERTICULUM

DIAGNOSIS

DIVERTICULUM WITH NON SPECIFIC INFLAMMATION.

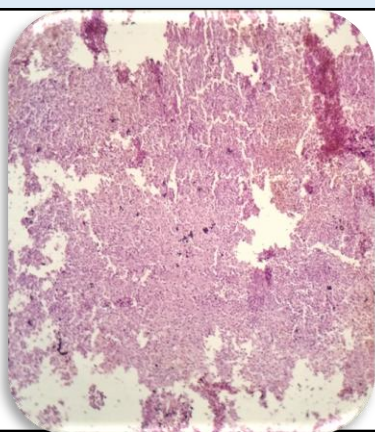

SPECIMEN

Diverticulum

GROSSING

Received 8x4 cm tubular tissue piece.

Microscopy

1. Section examined shows large number of inflammatory cells, polymorphs, lymphocytes and RBCs.
2. No granuloma seen.
3. No malignant cells seen.

Note : All biopsy specimen will be stored for 15 (fifteen) days, block and slides for 5 (five) years only from the time of receipt at the laboratory. No request, for any of the above, will be entertained after the due date.

Reference

- i) Rosai and Ackerman's Surgical Pathology.
- ii) Modern Surgical Pathology.

Gulshan Yadav, MD
Consultant Pathologist