

Patient Name	Mrs. NEELIMA SHARMA	Client Name	Lifeaid Wellness Centre	Specimen Received	15/08/2018
Age/Sex	27/F			Specimen Type	Tissue
Patient ID	011808150103	Client Code	MolQ1476CM	Collection Date	15/08/2018
Specimen ID	MOLQ/B-852/18	Ref. Doctor		Report Date	17/08/2018

SURGICAL PATHOLOGY REPORT

APPENDIX.

DIAGNOSIS

ACUTE APPENDICITIS.

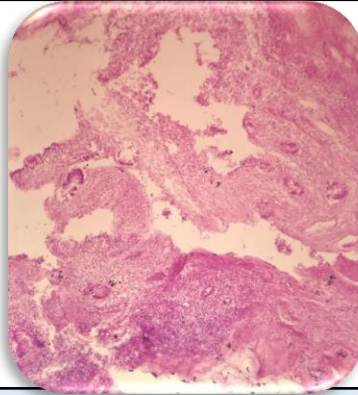

SPECIMEN

Appendix.

GROSS

Received autolyzed 6.5 x 0.7 cm greyish white tissue piece.

Microscopy

1. Section examined shows lymphoid follicles with ulcerative mucosa.
2. Deeper tissue shows inflammatory cells.

Note : All biopsy specimen will be stored for 15 (fifteen) days, block and slides for 5 (five) years only from the time of receipt at the laboratory. No request, for any of the above, will be entertained after the due date.

Reference

- i) Rosai and Ackerman's Surgical Pathology.
- ii) Modern Surgical Pathology.

Gulshan Yadav, MD
Consultant Pathologist