

Patient Name	Mrs. SHAKUNTLA	Client Name	Shri Balaji Multispeciality Hospital-Gurgaon	Specimen Received	13/08/2018
Age/Sex	38/F	Client Code	MolQ1269CM	Specimen Type	Tissue
Patient ID	011808130074	Ref. Doctor		Collection Date	13/08/2018
Specimen ID	MOLQ/B-849-18			Report Date	17/08/2018

SURGICAL PATHOLOGY REPORT

LEFT OVARIAN CYST

DIAGNOSIS

SIMPLE OVARIAN CYST

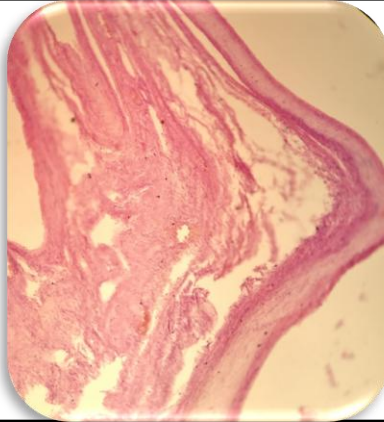

SPECIMEN

Left Ovarian Cyst

GROSSING

Received 7x8cm cyst multiloculated with clear fluid and tube.

Microscopy

- Section examined shows ovarian tissue with cuboidal lining epithelium and small round nucleus and tube unremarkable.

Note : All biopsy specimen will be stored for 15 (fifteen)days, block and slides for 5(five) years only from the time of receipt at the laboratory. No request ,for any of the above ,will be entertained after the due date.

Reference

- Rosai and Ackerman's Surgical Pathology.
- Modern Surgical Pathology.

Gulshan Yadav, MD
Consultant Pathologist