

<b>Patient Name</b>	Mrs. SARITA	<b>Client Name</b>	R. B. Path Lab, Sohna	<b>Specimen Received</b>	10/07/2018
<b>Age/Sex</b>	22/F	<b>Client Code</b>	MolQ1756P	<b>Specimen Type</b>	Tissue
<b>Patient ID</b>	011808100122	<b>Ref. Doctor</b>		<b>Collection Date</b>	10/07/2018
<b>Specimen ID</b>	MOLQ/B-834-18			<b>Report Date</b>	16/07/2018

**SURGICAL PATHOLOGY REPORT**

**UNDER ARM**

**DIAGNOSIS**

**BENIGN CYSTIC LESION.**

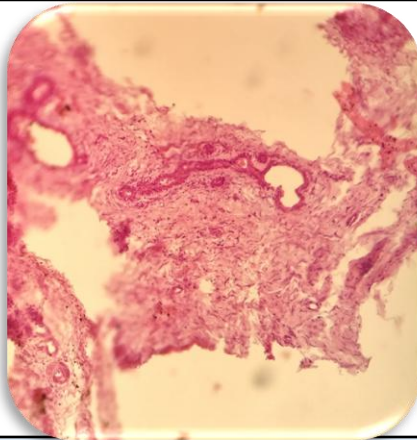

**SPECIMEN**

Under Arm

**GROSS**

Received 1x1cm greyish white tissue piece received bisected half.

**Microscopy**

1. Section examined shows fibro collagenous tissue, blood vessels and small cystic lining, RBCs with nerve bundles.
2. No granuloma and no malignant cells seen.

**Note :** All biopsy specimen will be stored for 15 (fifteen)days, block and slides for 5(five) years only from the time of receipt at the laboratory. No request ,for any of the above ,will be entertained after the due date.

**Reference**

- i) Rosai and Ackerman's Surgical Pathology.
- ii) Modern Surgical Pathology.

**Gulshan Yadav, MD  
Consultant Pathologist**