

Patient Name	Mrs. SUMAN	Client Name	Polaris Hospital, Gurgaon	Specimen Received	07/08/2018
Age/Sex	29/F	Client Code	MolQ1476CM	Specimen Type	Tissue
Patient ID	011808070055	Ref. Doctor		Collection Date	07/08/2018
Specimen ID	MOLQ/B-818/18			Report Date	10/08/2018

SURGICAL PATHOLOGY REPORT

TUBAL LIGATION.

DIAGNOSIS

BILATERAL FALLOPION TUBES CONFIRMED AND UNREMARKABLE.

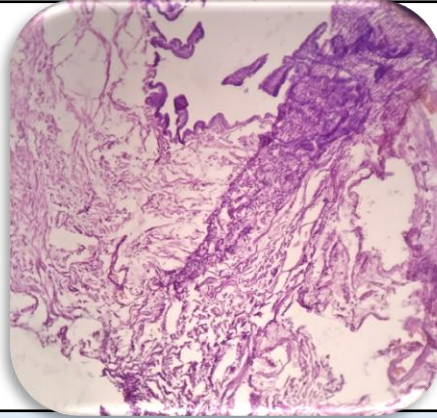

SPECIMEN

Tubal ligation.

GROSS

Received 0.5 x 0.5cm bilateral tubes in the same container.

Microscopy

1. Section examined shows bilateral fallopion tubes confirmed and unremarkable.

Note : All biopsy specimen will be stored for 15 (fifteen)days, block and slides for 5(five) years only from the time of receipt at the laboratory. No request ,for any of the above ,will be entertained after the due date.

Reference

- i) Rosai and Ackerman's Surgical Pathology.
- ii) Modern Surgical Pathology.

Gulshan Yadav, MD
Consultant Pathologist