

Patient Name	Mrs. CHANDERKALA	Client Name	Navjeevan Hospital (Rohtak)	Specimen Received	06/08/2018
Age/Sex	66/F	Client Code	MolQ1297CM	Specimen Type	Tissue
Patient ID	011808060311	Ref. Doctor		Collection Date	06/08/2018
Specimen ID	MOLQ/B-817-18			Report Date	10/08/2018

SURGICAL PATHOLOGY REPORT
GUM AND BUCCAL VESTIBULE

DIAGNOSIS

BENIGN FIBROUS LESION IN THE SAMPLE RECEIVED

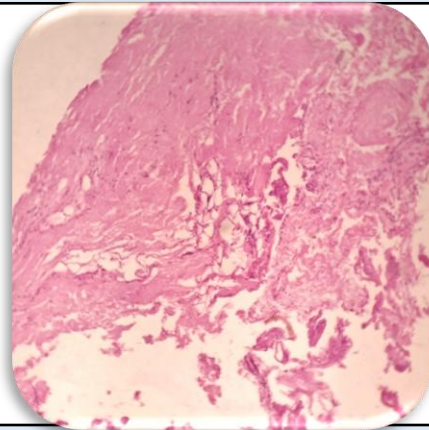

SPECIMEN

Gum and Buccal vestibule

GROSSING

Received 1x1cm greyish white tissue piece.

Microscopy

- Section examined shows fibrocollagenous tissue with fat cells and muscle bundles and varying size of blood vessels and mild to moderate inflammatory cells.

Note : All biopsy specimen will be stored for 15 (fifteen)days, block and slides for 5(five) years only from the time of receipt at the laboratory. No request ,for any of the above ,will be entertained after the due date.

Reference

- Rosai and Ackerman's Surgical Pathology.
- Modern Surgical Pathology.

Gulshan Yadav, MD
Consultant Pathologist