

Patient Name	Mrs. HEMANTI	Client Name	Patient Care Diagnostics,	Specimen Received	04/08/2018
Age/Sex	28/F		Faridabad	Specimen Type	Tissue
Patient ID	011808040175	Client Code	MolQ1774CM	Collection Date	04/08/2018
Specimen ID	MOLQ/B-807-18	Ref. Doctor		Report Date	08/08/2018

SURGICAL PATHOLOGY REPORT
FIBROADENOMA BREAST

DIAGNOSIS

**BENIGN BREAST LESION.
 KINDLY, CO-RELATE RADIOLOGICALLY**

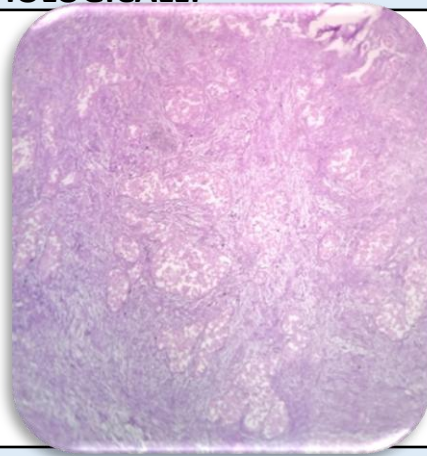

SPECIMEN
 Fibroadenoma Breast

GROSS
 Received 1x2 cm greyish white tissue piece.

Microscopy

- Section examined shows large number of fibro collagenous tissue (arranged in bundles and in fascicles) with few ductal cells and blood vessels.

Note : All biopsy specimen will be stored for 15 (fifteen)days, block and slides for 5(five) years only from the time of receipt at the laboratory. No request ,for any of the above ,will be entertained after the due date.

Reference

- Rosai and Ackerman's Surgical Pathology.
- Modern Surgical Pathology.

Gulshan Yadav, MD
Consultant Pathologist