

Patient Name	Mr. RAM PRASAD	Client Name	Civil Hospital-P	Specimen Received	04/08/2018
Age/Sex	62/M		Gurgaon	Specimen Type	Tissue
Patient ID	011808040148	Client Code	MolQ1681P	Collection Date	04/08/2018
Specimen ID	MOLQ/B-806-18	Ref. Doctor		Report Date	08/08/2018

SURGICAL PATHOLOGY REPORT

LIPOMA RIGHT FOREARM

DIAGNOSIS

FIBROLIPOMA

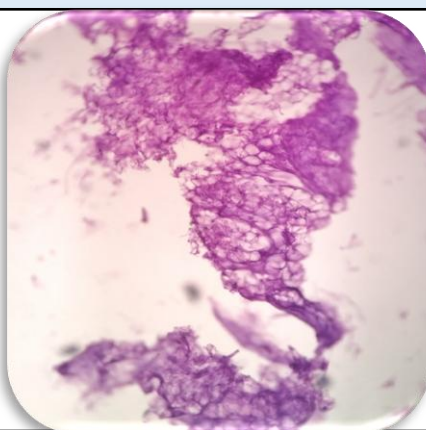

SPECIMEN

Lipoma Right Forearm

GROSSING

Received 1x2 cm yellowish tissue piece. E/A

Microscopy

1. Section examined shows mature adipose cells, fibro collagenous tissue.
2. No malignant cells seen.

Note : All biopsy specimen will be stored for 15 (fifteen)days, block and slides for 5(five) years only from the time of receipt at the laboratory. No request ,for any of the above ,will be entertained after the due date.

Reference

- i) Rosai and Ackerman's Surgical Pathology.
- ii) Modern Surgical Pathology.

Gulshan Yadav, MD
Consultant Pathologist