

Patient Name	Mrs. SUNITA	Client Name	Asian Diagnostic Centre	Specimen Received	03/08/2018
Age/Sex	48/M		New Delhi	Specimen Type	Tissue
Patient ID	011808030202	Client Code		Collection Date	03/08/2018
Specimen ID	MOLQ/B-800-18	Ref. Doctor		Report Date	08/08/2018

SURGICAL PATHOLOGY REPORT

SKIN TAG

DIAGNOSIS

SKIN TAG

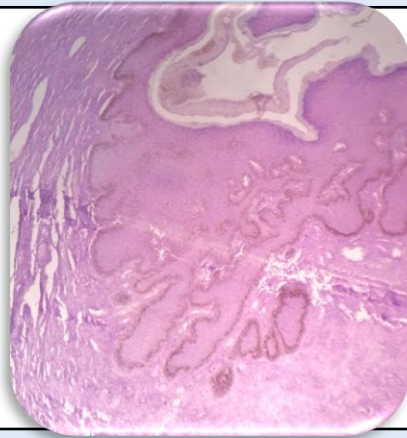

SPECIMEN

SKIN TAG

GROSSING

Received 4x3 cm greyish white tissue piece.

Microscopy

1. Section examined shows squamous epithelial lining, fibrocollagenous tissue, blood vessels.
2. No malignant and no granuloma seen.

Note : All biopsy specimen will be stored for 15 (fifteen) days, block and slides for 5 (five) years only from the time of receipt at the laboratory. No request, for any of the above, will be entertained after the due date.

Reference

- i) Rosai and Ackerman's Surgical Pathology.
- ii) Modern Surgical Pathology.

A handwritten signature in black ink, appearing to read 'Gulshan', written over a light blue rectangular background.

Gulshan Yadav, MD
Consultant Pathologist