

Patient Name	Mr. JAG BIR SINGH	Client Name	Vandana Hospital	Specimen Received	03/08/2018
Age/Sex	58/M		Gurgaon	Specimen Type	Tissue
Patient ID	011808030172	Client Code	MOLQ1001P	Collection Date	03/08/2018
Specimen ID	MOLQ/B-799-18	Ref. Doctor		Report Date	07/08/2018

SURGICAL PATHOLOGY REPORT

GALL BLADDER.

DIAGNOSIS

CHOLECYSTITIS AND CHOLELITHIASIS.

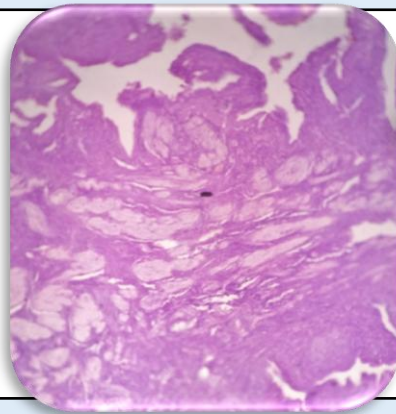

SPECIMEN

Gall Bladder.

GROSS

Received 6.5x3.2cm long gall bladder. Cut section shows tiny stone.


Microscopy

1. Section examined shows ulcerative mucosa and Rokitansky Aschoff sinuses with fibrocollagenous tissue.

Note : All biopsy specimen will be stored for 15 (fifteen) days, block and slides for 5 (five) years only from the time of receipt at the laboratory. No request, for any of the above, will be entertained after the due date.

Reference

- i) Rosai and Ackerman's Surgical Pathology.
- ii) Modern Surgical Pathology.



Gulshan Yadav, MD
Consultant Pathologist