Client Name Accurate Path (C), Agra **Patient Name** Mrs. JANKI Specimen Received 03/08/2018 Age/Sex Specimen Type 21/F Tissue Patient ID **Client Code** MolQ1671CM 011808030001 03/08/2018 **Collection Date** Ref. Doctor Specimen ID MOLQ/B-795-18 Report Date 07/08/2018

SURGICAL PATHOLOGY REPORT OVARIAN CYST.

DIAGNOSIS

DERMOID CYST

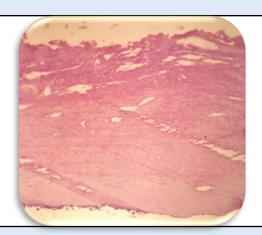

SPECIMEN

Ovarian cyst.

GROSSING

Received 7.0x6.0xcm cystic tissue piece cut section shows cheesy material with hair.

Microscopy

- 1. Section examined shows ovarian tissue with keratin, blood vessels.
- 2. No malignant and no granuloma seen.

Note: All biopsy specimen will be stored for 15 (fifteen)days, block and slides for 5(five) years only from the time of receipt at the laboratory. No request ,for any of the above ,will be entertained after the due date.

Reference

- i) Rosai and Ackerman's Surgical Pathology.
- ii) Modern Surgical Pathology.

Gulshan Yadav, MD Consultant Pathologist

Report generated at MolQ Laboratory, Gurgaon