

Patient Name	Mrs. SHIKHA	Client Name	Lifeaid Wellness Centre.	Specimen Received	01/08/2018
Age/Sex	35/F	Client Code	MolQ1476CM	Specimen Type	Tissue
Patient ID	011808010024	Ref. Doctor	DR ANAND YADAV	Collection Date	01/08/2018
Specimen ID	MOLQ/B-785-18			Report Date	06/08/2018

SURGICAL PATHOLOGY REPORT
PILONIDAL SINUS.

DIAGNOSIS

NON SPECIFIC INFLAMMATION

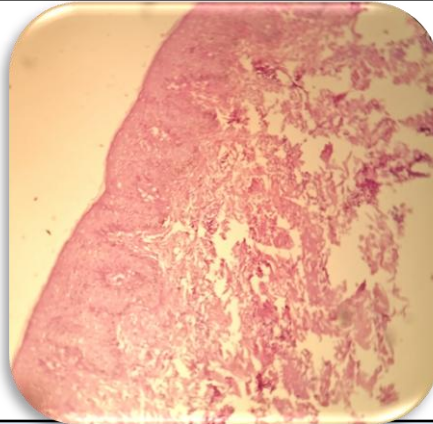

SPECIMEN

Pilonidal sinus.

GROSSING

Received 4.0x3.0cm greyish white tissue piece with skin attached with yellowish type with sinus tract.

Microscopy

1. Section examined shows squamous epithelial lining round to oval nucleus.
2. Deeper part shows fibrocollagenous tissue with inflammatory cell.

Note : All biopsy specimen will be stored for 15 (fifteen) days, block and slides for 5 (five) years only from the time of receipt at the laboratory. No request ,for any of the above ,will be entertained after the due date.

Reference

- i) Rosai and Ackerman's Surgical Pathology.
- ii) Modern Surgical Pathology.

Gulshan Yadav, MD
Consultant Pathologist