

Patient Name	Mrs. HALEEMA	Client Name	A-One Collection Centre,	Specimen Received	27/08/2018
Age/Sex	55/F		Jammu & Kashmir	Specimen Type	Tissue
Patient ID	041807270002	Client Code	MolQ1767P	Collection Date	27/08/2018
Specimen ID	MOLQ/B-766-18	Ref. Doctor		Report Date	03/08/2018

SURGICAL PATHOLOGY REPORT

ANORECTAL HARD TISSUE

DIAGNOSIS

INFLAMMATORY LESION

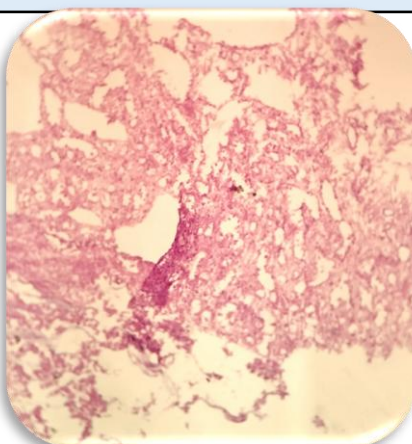

SPECIMEN

Anorectal Hard Tissue

GROSS

Received multiple greyish white tissue piece.

Microscopy

1. Section examined shows autolytic changes in the submucosal glands with squamous epithelial cells having small round nucleus with fibro collagenous tissue, blood vessels and inflammatory cells.
2. No granuloma seen.
3. No malignant cells seen in the sample received.

Note : All biopsy specimen will be stored for 15 (fifteen) days, block and slides for 5 (five) years only from the time of receipt at the laboratory. No request ,for any of the above ,will be entertained after the due date.

Reference

- i) Rosai and Ackerman's Surgical Pathology.
- ii) Modern Surgical Pathology.

A handwritten signature in black ink, appearing to read 'Gulshan', written over a light blue rectangular background.

Gulshan Yadav, MD
Consultant Pathologist