

<b>Patient Name</b>	Mrs. HAJARA	<b>Client Name</b>	A-One Collection Centre, Jammu & Kashmir	<b>Specimen Received</b>	21/07/2018
<b>Age/Sex</b>	44/F	<b>Client Code</b>	MolQ1767P	<b>Specimen Type</b>	Tissue
<b>Patient ID</b>	041807210033	<b>Ref. Doctor</b>	HEALTH CRESENT/LAB	<b>Collection Date</b>	21/07/2018
<b>Specimen ID</b>	MOLQ/B-738/18			<b>Report Date</b>	28/07/2018

## SURGICAL PATHOLOGY REPORT

### UTERUS

#### DIAGNOSIS

**CHRONIC CERVICITIS.**

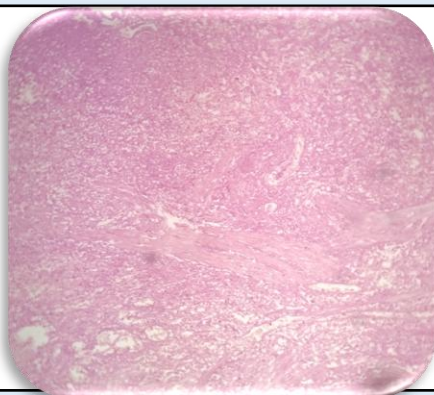

#### SPECIMEN

Uterus

#### GROSS

Received 11 x 6.5 cm uterus with cervix with bilateral adnexa. Ovary size: 3x 2, 3x3 cm.

#### Microscopy

Section examined shows

- A) Endometrium shows proliferative phase,  
Myometrium shows Adenomyosis,  
Cervix shows mononuclear inflammatory cells.
- B) Ovary shows simple cyst and tube unremarkable.
- C) Other ovary shows simple cyst and tube unremarkable.

**Note :** All biopsy specimen will be stored for 15 (fifteen) days, block and slides for 5 (five) years only from the time of receipt at the laboratory. No request, for any of the above, will be entertained after the due date.

#### Reference

- i) Rosai and Ackerman's Surgical Pathology.
- ii) Modern Surgical Pathology.

**Gulshan Yadav, MD**  
Consultant Pathologist