

Patient Name	Master. KUSHAGR	Client Name	Path Star Diagnostic,	Specimen Received	28/07/2018
Age/Sex	3/M		Delhi	Specimen Type	Tissue
Patient ID	011807280275	Client Code	MOLQ1098CM	Collection Date	28/07/2018
Specimen ID	MOLQ/B-773-18	Ref. Docto		Report Date	31/07/2018

SURGICAL PATHOLOGY REPORT
CERVICAL LYMPH NODE RIGHT SIDE NECK.

DIAGNOSIS

REACTIVE LYMPHADENITIS.

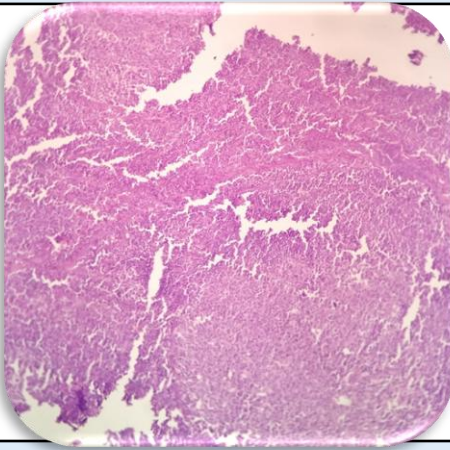

SPECIMEN

Cervical lymph node right side neck.

GROSS

Received 1x1.5cm lymph node greyish white tissue piece. E/half.

Microscopy

1. Section examined shows lymphoid follicle lymphocyte and centrocytes .
2. No granuloma seen.

Note : All biopsy specimen will be stored for 15 (fifteen)days, block and slides for 5(five) years only from the time of receipt at the laboratory. No request ,for any of the above ,will be entertained after the due date.

Reference

- i) Rosai and Ackerman's Surgical Pathology.
- ii) Modern Surgical Pathology.

Gulshan Yadav, MD
Consultant Pathologist