

Patient Name	Mrs. NAFISA BANO	Client Name	Life Care Path Lab, Tauru	Specimen Received	28/07/2018
Age/Sex	36/F	Client Code	MolQ1518P	Specimen Type	Tissue
Patient ID	011807280265	Ref. Doctor		Collection Date	28/07/2018
Specimen ID	MOLQ/B-772/18			Report Date	31/07/2018

SURGICAL PATHOLOGY REPORT

UTERUS

DIAGNOSIS

LEIOMYOMA.

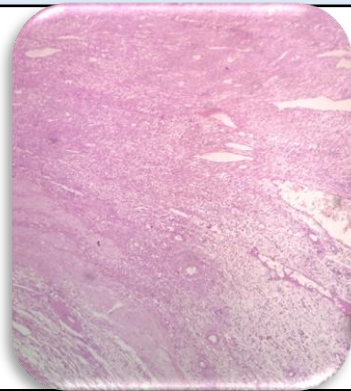

SPECIMEN

Uterus

GROSS

Received 10.8x4.9cm long uterus with cervix with bilateral adnexa ovary size 3.0x2.0cm other ovary size 2.0x2.5cm with tube.

Microscopy

Section examined shows.

Endometrium - proliferative phase.

Myometrium - muscle bundle.

Cervix - mononuclear inflammatory cell.

Ovary shows simple cyst, tube unremarkable.

Other ovary shows simple cyst and tube unremarkable.

Note : All biopsy specimen will be stored for 15 (fifteen) days, block and slides for 5 (five) years only from the time of receipt at the laboratory. No request, for any of the above, will be entertained after the due date.

Reference

- i) Rosai and Ackerman's Surgical Pathology.
- ii) Modern Surgical Pathology.


Gulshan Yadav, MD
Consultant Pathologist