

<b>Patient Name</b>	Mr. AKASH KUMAR	<b>Client Name</b>	Lifeaid Wellness Centre	<b>Specimen Received</b>	26/07/2018
<b>Age/Sex</b>	26/F	<b>Client Code</b>	MolQ1476CM	<b>Specimen Type</b>	Tissue
<b>Patient ID</b>	011807270065	<b>Ref. Doctor</b>	DR SAURABH DESWAL	<b>Collection Date</b>	26/07/2018
<b>Specimen ID</b>	MOLQ/B-765/18			<b>Report Date</b>	30/07/2018

## SURGICAL PATHOLOGY REPORT

### APPENDIX.

#### DIAGNOSIS

**ACUTE APPENDICITIS.**

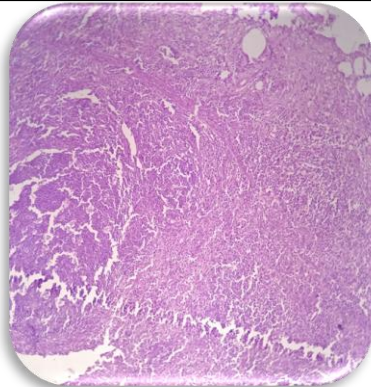

#### SPECIMEN

Appendix.

#### GROSS

Received 7.0x0.8cm long appendix cut section shows fecolith.

#### Microscopy

1. Section examined shows lymphoid follicles with ulcerative mucosa.
2. Deeper tissue shows inflammatory cells.

**Note :** All biopsy specimen will be stored for 15 (fifteen) days, block and slides for 5 (five) years only from the time of receipt at the laboratory. No request, for any of the above, will be entertained after the due date.

#### Reference

- i) Rosai and Ackerman's Surgical Pathology.
- ii) Modern Surgical Pathology.

A handwritten signature in black ink, appearing to read 'Gulshan', written over a light blue rectangular background.

**Gulshan Yadav, MD  
Consultant Pathologist**