

Patient Name	Mr. PARMAR	Client Name	Patient Care Diagnostics,	Specimen Received	23/07/2018
Age/Sex	64/M		Faridabad	Specimen Type	Tissue
Patient ID	011807230219	Client Code	MolQ1774CM	Collection Date	23/07/2018
Specimen ID	MOLQ/B-746-18	Ref. Doctor	OM HOSPITAL	Report Date	30/07/2018

SURGICAL PATHOLOGY REPORT

TURP (PROSTRATE)

DIAGNOSIS

PROSTATIC ADENOCARCINOMA. GLEASONS SCORE 7

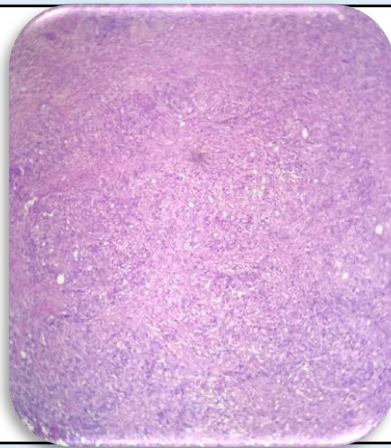

SPECIMEN

TURP (Prostrate)

GROSS

Specimen Size:
3.0 x 4.0 x 3.0 cm in aggregate.

Microscopy

Histologic Type

Adenocarcinoma

Histologic Grade

Gleason Pattern

Primary (Predominant) Pattern

Grade 4

Secondary Pattern

Grade 3

Total Gleason Score: 7

Periprostatic Fat Invasion:

Not identified

Seminal Vesicle Invasion:

Not identified

Lymph-Vascular Invasion

Not present

Perineural Invasion

Not present. **Note :** All biopsy specimen will be stored for 15 (fifteen) days, block and slides for 5 (five) years only from the time of receipt at the laboratory. No request ,for any of the above ,will be entertained after the due date.

Reference

- i) Rosai and Ackerman's Surgical Pathology.
- ii) Modern Surgical Pathology.

Gulshan Yadav, MD
Consultant Pathologist