

<b>Patient Name</b>	Mrs. MEERA DEVI	<b>Client Name</b>	Accurate Path (C), Agra	<b>Specimen Received</b>	26/07/2018
<b>Age/Sex</b>	35/F	<b>Client Code</b>	MolQ1671CM	<b>Specimen Type</b>	Tissue
<b>Patient ID</b>	011807250365	<b>Ref. Doctor</b>		<b>Collection Date</b>	26/07/2018
<b>Specimen ID</b>	MOLQ/B-759/18			<b>Report Date</b>	28/07/2018

## SURGICAL PATHOLOGY REPORT

### UTERUS WITH BILATERAL ADNEXA

#### DIAGNOSIS

**CHRONIC CERVICITIS.**

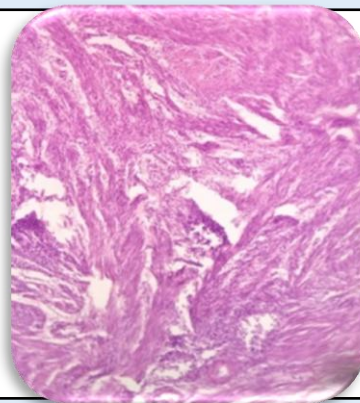

#### SPECIMEN

Uterus with bilateral adnexa

#### GROSS

Received 10.0x4.8cm uterus with cervix with bilateral adnexa ovary size 6.0x3.2cm and 5.0x4.2cm ovary with tube.

#### Microscopy

Section examined shows.

- A) Endometrium - proliferative phase.
- Myometrium - muscle bundle.
- Cervix - mononuclear inflammatory cells.
- B) Simple cyst and tube unremarkable.
- C) Other ovary and tube unremarkable.

**Note :** All biopsy specimen will be stored for 15 (fifteen) days, block and slides for 5 (five) years only from the time of receipt at the laboratory. No request, for any of the above, will be entertained after the due date.

#### Reference

- i) Rosai and Ackerman's Surgical Pathology.
- ii) Modern Surgical Pathology.

**Gulshan Yadav, MD**  
Consultant Pathologist