

Patient Name	Mr. ILLAH PRAKASH	Client Name	Civil Hospital-P,	Specimen Received	25/07/2018
Age/Sex	34/M		Gurgaon.	Specimen Type	Tissue
Patient ID	011807250246	Client Code	MolQ1681P	Collection Date	25/07/2018
Specimen ID	MOLQ/B-757-18	Ref. Doctor	DR PRADEEP YADAV	Report Date	28/07/2018

SURGICAL PATHOLOGY REPORT

LIPOMA

DIAGNOSIS

LIPOMA

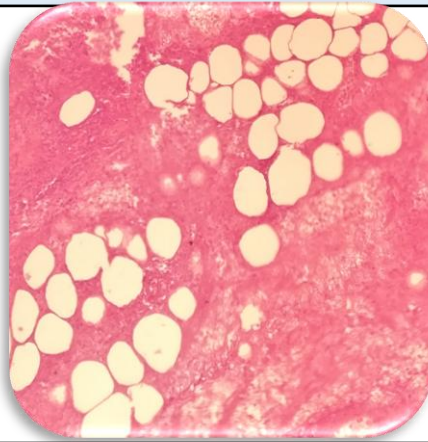

SPECIMEN

Lipoma

GROSS

Received 4.0x5.2cm yellowish tissue piece.

Microscopy

1. Section examined shows mature adipose cells
2. No malignant and no granuloma seen.

Note : All biopsy specimen will be stored for 15 (fifteen)days, block and slides for 5(five) years only from the time of receipt at the laboratory. No request ,for any of the above ,will be entertained after the due date.

Reference

- i) Rosai and Ackerman's Surgical Pathology.
- ii) Modern Surgical Pathology.

Gulshan Yadav, MD
Consultant Pathologist