

Patient Name	Mr. GIRWAR LAL	Client Name	Chiranjeev Path Lab,	Specimen Received	25/07/2018
Age/Sex	48/M		Gurgaon	Specimen Type	Tissue
Patient ID	011807250030	Client Code	MOLQ1019P	Collection Date	25/07/2018
Specimen ID	MOLQ/B-752-18	Ref. Doctor		Report Date	27/07/2018

SURGICAL PATHOLOGY REPORT

GALL BLADDER.

DIAGNOSIS

CHOLECYSTITIS AND CHOLELITHIASIS.

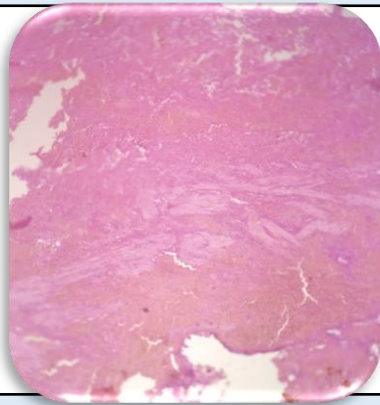

SPECIMEN

Gall Bladder.

GROSS

Received 11.0 x 3.4 cm long gall bladder. Cut section shows stones.

Microscopy

1. Section examined shows ulcerative mucosa and Rokitansky-Aschoff sinuses with fibrocollagenous tissue.

Note : All biopsy specimen will be stored for 15 (fifteen) days, block and slides for 5 (five) years only from the time of receipt at the laboratory. No request, for any of the above, will be entertained after the due date.

Reference

- i) Rosai and Ackerman's Surgical Pathology.
- ii) Modern Surgical Pathology.

**Gulshan Yadav, MD
Consultant Pathologist**