

Patient Name	Mrs. SUSHMA	Client Name	Civil Hospital-P, Gurgaon	Specimen Received	21/07/2018
Age/Sex	25/F	Client Code	MolQ1681P	Specimen Type	Tissue
Patient ID	011807210208	Ref. Doctor		Collection Date	21/07/2018
Specimen ID	MOLQ/B-743-18			Report Date	26/07/2018

SURGICAL PATHOLOGY REPORT
FIBROADENOMA (BREAST)

DIAGNOSIS

FIBROCYSTIC CHANGE.

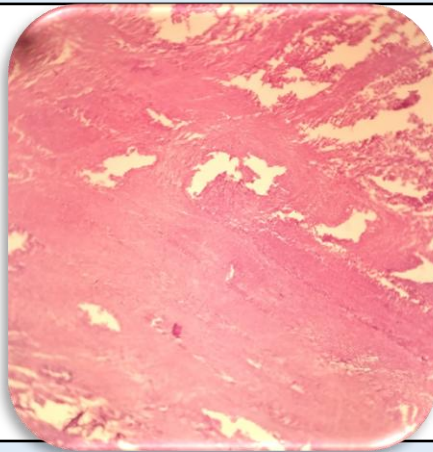

SPECIMEN

Fibroadenoma (Breast)

GROSS

Received 3.0 x 2.1cm greyish white tissue piece.

Microscopy

1. Section examined shows large number of duct few duct of cystically dilated surround by fibrocollagenous tissue.

Note : All biopsy specimen will be stored for 15 (fifteen)days, block and slides for 5(five) years only from the time of receipt at the laboratory. No request ,for any of the above ,will be entertained after the due date.

Reference

- i) Rosai and Ackerman's Surgical Pathology.
- ii) Modern Surgical Pathology.

Gulshan Yadav, MD
Consultant Pathologist