

Patient Name	Mr. M-AFZAL / ALSOO	Client Name	A-One Collection Centre,	Specimen Received	21/07/2018
Age/Sex	50/M		Jammu & Kashmir	Specimen Type	Tissue
Patient ID	041807210034	Client Code	MolQ1767P	Collection Date	21/07/2018
Specimen ID	MOLQ/B-740-18	Ref. Doctor	HEALTH CRESENT-LAB	Report Date	23/07/2018

SURGICAL PATHOLOGY REPORT

GALL BLADDER.

DIAGNOSIS

CHOLECYSTITIS AND CHOLELITHIASIS.

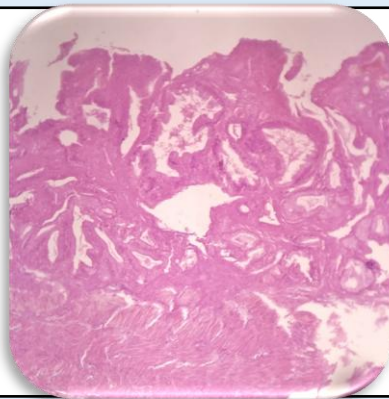

SPECIMEN

Gall Bladder.

GROSS

Received 10.0 x 4.2 cm long gall bladder. Cut section shows stones.

Microscopy

- Section examined shows ulcerative mucosa and Rokitansky-Aschoff sinuses with fibrocollagenous tissue.

Note : All biopsy specimen will be stored for 15 (fifteen) days, block and slides for 5 (five) years only from the time of receipt at the laboratory. No request, for any of the above, will be entertained after the due date.

Reference

- Rosai and Ackerman's Surgical Pathology.
- Modern Surgical Pathology.

**Gulshan Yadav, MD
Consultant Pathologist**