

Patient Name	Mrs. SOMWATI DEVI	Client Name	Accu Path Lab,	Specimen Received	21/07/2018
Age/Sex	50/F		Gurgaon	Specimen Type	Tissue
Patient ID	011807210012	Client Code	MolQ1222CM	Collection Date	21/07/2018
Specimen ID	MOLQ/B-737-18	Ref. Doctor		Report Date	23/07/2018

SURGICAL PATHOLOGY REPORT

GALL BLADDER.

DIAGNOSIS

CHOLECYSTITIS AND CHOLELITHIASIS.

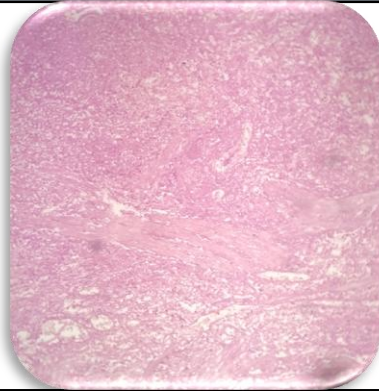

SPECIMEN

Gall Bladder.

GROSS

Received 10.0 x 4.2 cm long gall bladder already cut open with stones.

Microscopy

1. Section examined shows ulcerative mucosa and Rokitansky-Aschoff sinuses with fibrocollagenous tissue.

Note : All biopsy specimen will be stored for 15 (fifteen) days, block and slides for 5 (five) years only from the time of receipt at the laboratory. No request, for any of the above, will be entertained after the due date.

Reference

- i) Rosai and Ackerman's Surgical Pathology.
- ii) Modern Surgical Pathology.

**Gulshan Yadav, MD
Consultant Pathologist**