

<b>Patient Name</b>	<b>Mrs. NISHA</b>	<b>Client Name</b>	Health Medicos,	<b>Specimen Received</b>	20/07/2018
<b>Age/Sex</b>	28/F		Rohtak	<b>Specimen Type</b>	Tissue
<b>Patient ID</b>	011807200268	<b>Client Code</b>	MolQ1394CM	<b>Collection Date</b>	20/07/2018
<b>Specimen ID</b>	MOLQ/B-735/18	<b>Ref. Doctor</b>		<b>Report Date</b>	23/07/2018

## SURGICAL PATHOLOGY REPORT

### ENDOMETRIUM

#### DIAGNOSIS

**DISORDERED PROLIFERATIVE PHASE**



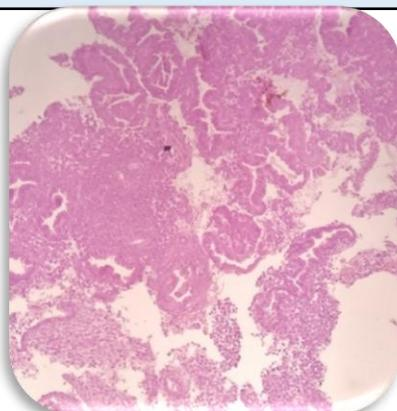

#### **SPECIMEN**

Endometrium.

#### **GROSS**

Received in multiple greyish white tissue pieces.

#### **Microscopy**

1. Section examined shows small and tortuous endometrial glands lined by cuboidal to columnar epithelial lining with round to oval nucleus.
2. Stroma shows mononuclear inflammatory cells.
3. No granuloma seen.
4. No malignant cells seen.

**Note :** All biopsy specimen will be stored for 15 (fifteen) days, block and slides for 5 (five) years only from the time of receipt at the laboratory. No request, for any of the above, will be entertained after the due date.

#### **Reference**

- i) Rosai and Ackerman's Surgical Pathology.
- ii) Modern Surgical Pathology.

**Gulshan Yadav, MD**  
Consultant Pathologist