

Patient Name	Mrs. KAJAL	Client Name	Civil Hospital-P Gurgaon	Specimen Received	20/07/2018
Age/Sex	19/M	Client Code	MolQ1681P	Specimen Type	Tissue
Patient ID	011807200252	Ref. Doctor	DR SAURABH DESWAL	Collection Date	20/07/2018
Specimen ID	MOLQ/B-734/18			Report Date	24/07/2018

SURGICAL PATHOLOGY REPORT

APPENDIX.

DIAGNOSIS

ACUTE APPENDICITIS.

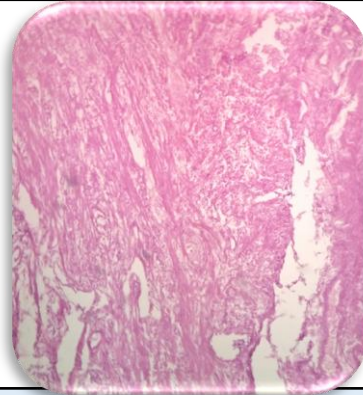

SPECIMEN

Appendix.

GROSS

Received 4.0 x 0.5 cm long appendix. Cut section shows fecolith.

Microscopy

1. Section examined shows lymphoid follicles with ulcerative mucosa.
2. Deeper tissue shows inflammatory cells.

Note : All biopsy specimen will be stored for 15 (fifteen) days, block and slides for 5 (five) years only from the time of receipt at the laboratory. No request, for any of the above, will be entertained after the due date.

Reference

- i) Rosai and Ackerman's Surgical Pathology.
- ii) Modern Surgical Pathology.

**Gulshan Yadav, MD
Consultant Pathologist**