

Patient Name	Mrs. BASNT KAUR	Client Name	Samvedna Hospital,	Specimen Received	20/07/2018
Age/Sex	65/F		Narnaul	Specimen Type	Tissue
Patient ID	011807200293	Client Code	MolQ1794CW	Collection Date	20/07/2018
Specimen ID	MOLQ/B-736-18	Ref. Doctor		Report Date	23/07/2018

SURGICAL PATHOLOGY REPORT

GALL BLADDER.

DIAGNOSIS

CHOLECYSTITIS AND CHOLELITHIASIS.

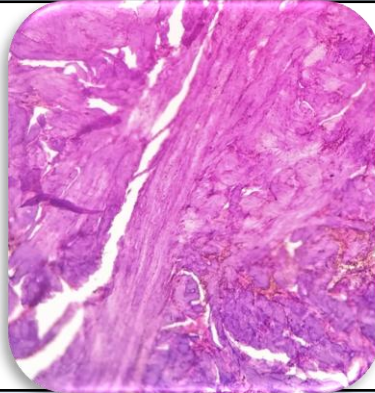

SPECIMEN

Gall Bladder.

GROSS

Received 5.8 x 2.1 cm long gall bladder. Cut section shows stones.

Microscopy

1. Section examined shows ulcerative mucosa and rokitansky aschoff sinus with fibrocollagenous tissue.

Note : All biopsy specimen will be stored for 15 (fifteen)days, block and slides for 5(five) years only from the time of receipt at the laboratory. No request ,for any of the above ,will be entertained after the due date.

Reference

- i) Rosai and Ackerman's Surgical Pathology.
- ii) Modern Surgical Pathology.

**Gulshan Yadav, MD
Consultant Pathologist**