

Patient Name	Mr. VINOD	Client Name	Kaushik Laboratory (Ullawas)	Specimen Received	19/07/2018
Age/Sex	25/F	Client Code	MolQ1566P	Specimen Type	Tissue
Patient ID	011807200135	Ref. Doctor		Collection Date	19/07/2018
Specimen ID	MOLQ/B-730-18			Report Date	21/07/2018

SURGICAL PATHOLOGY REPORT
LEFT GRADE III - IV COLITIS.

DIAGNOSIS

CHRONIC INFLAMMATION.

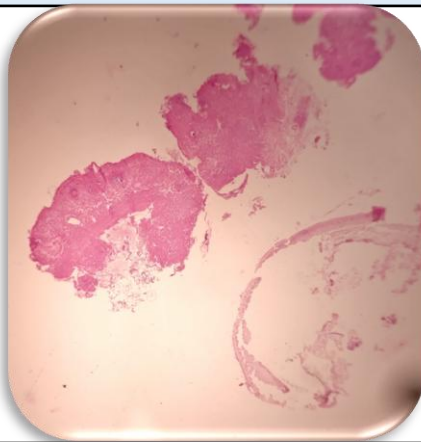

SPECIMEN

Left Grade III - IV colitis.

GROSS

Received tiny tissue piece greyish white in color.

Microscopy

1. Section examined shows few submucosal glands with cuboidal lining epithelium, large number of mononuclear inflammatory cell.
2. Section also shows muscularis mucosa.
3. Section also shows parasitic cyst?
4. No granuloma seen.

Note : All biopsy specimen will be stored for 15 (fifteen)days, block and slides for 5(five) years only from the time of receipt at the laboratory. No request ,for any of the above ,will be entertained after the due date.

Reference

- i) Rosai and Ackerman's Surgical Pathology.
- ii) Modern Surgical Pathology.

Gulshan Yadav, MD
Consultant Pathologist