

Patient Name	Mr. RAHUL	Client Name	Brijanand Path Lab	Specimen Received	19/07/2018
Age/Sex	26/F	Client Code	MOLQ1133CM	Specimen Type	Tissue
Patient ID	011807190294	Ref. Doctor		Collection Date	19/07/2018
Specimen ID	MOLQ/B-728-18			Report Date	21/07/2018

SURGICAL PATHOLOGY REPORT

UPPER THIGH

DIAGNOSIS

BENIGN HYPERKERATOTIC LESION.

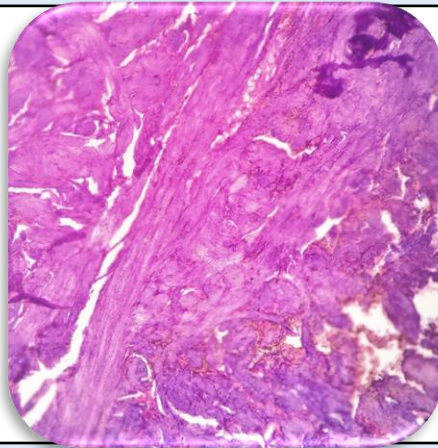

SPECIMEN

Upper Thigh

GROSS

Received 5.0 x 4.0 cm greyish white tissue piece.
Cut section shows cheesy material.

Microscopy

1. Section examined shows squamous epithelial lining with hyperkeratosis and parakeratosis.
2. Deeper tissue shows fibro collagenous tissue and blood vessels.

Note : All biopsy specimen will be stored for 15 (fifteen)days, block and slides for 5(five) years only from the time of receipt at the laboratory. No request ,for any of the above ,will be entertained after the due date.

Reference

- i) Rosai and Ackerman's Surgical Pathology.
- ii) Modern Surgical Pathology.

Gulshan Yadav, MD
Consultant Pathologist