

Patient Name	Mr. BIRJESH SINGH	Client Name	Civil Hospital-P	Specimen Received	17/07/2018
Age/Sex	10/F		Gurgaon.	Specimen Type	Tissue
Patient ID	011807170327	Client Code	MOLQ1681CM	Collection Date	17/07/2018
Specimen ID	MOLQ/B-721-18	Ref. Doctor		Report Date	21/07/2018

SURGICAL PATHOLOGY REPORT

CYST FOOT

DIAGNOSIS

BENIGN MESENCHYMAL LESION (HEMANGIOMA)

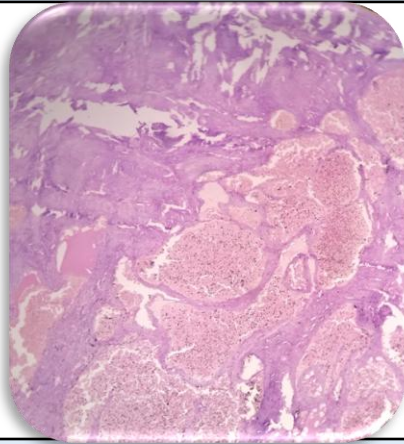

SPECIMEN

Upper Thigh

GROSS

Received 3.0 x 2.0 cm greyish white tissue piece.

Microscopy

- Section examined shows large number of blood vessels, fibro collagenous tissue with mature adipose cells.

Note : All biopsy specimen will be stored for 15 (fifteen)days, block and slides for 5(five) years only from the time of receipt at the laboratory. No request ,for any of the above ,will be entertained after the due date.

Reference

- Rosai and Ackerman's Surgical Pathology.
- Modern Surgical Pathology.

Gulshan Yadav, MD
Consultant Pathologist