

Patient Name	GH HASSAN/BAGH	Client Name	A-One Collection Centre,	Specimen Received	07/07/2018
Age/Sex	40/F		Jammu & Kashmir	Specimen Type	Tissue
Patient ID	041807070035	Client Code	MOLQ1681CM	Collection Date	07/07/2018
Specimen ID	MOLQ/B-671-18	Ref. Doctor		Report Date	16/07/2018

SURGICAL PATHOLOGY REPORT

HERNIA

DIAGNOSIS

HERNIAL SAC.

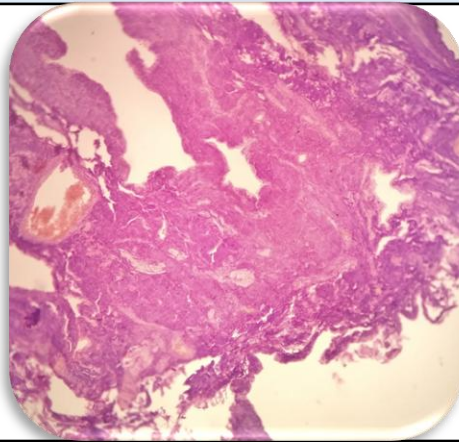

SPECIMEN

Hernia

GROSS

Received 3.0 x 3.0cms greyish white tissue piece.

Microscopy

1. Section examined shows fibro collagenous tissue with large number of blood vessels, mature adipose cells. Section also shows glands with small round nucleus.
2. No malignant and no granuloma seen.

Note : All biopsy specimen will be stored for 15 (fifteen)days, block and slides for 5(five) years only from the time of receipt at the laboratory. No request ,for any of the above ,will be entertained after the due date.

Reference

- i) Rosai and Ackerman's Surgical Pathology.
- ii) Modern Surgical Pathology.

Gulshan Yadav, MD
Consultant Pathologist