

Patient Name	Mrs. SUSHILA DEVI	Client Name	Samvedna Hospital,	Specimen Received	18/07/2018
Age/Sex	45/F		Narnaul	Specimen Type	Tissue
Patient ID	011807180337	Client Code	MolQ1794CW	Collection Date	18/07/2018
Specimen ID	MOLQ/B-725-18	Ref. Doctor	DR MANOJ YADAV	Report Date	20/07/2018

SURGICAL PATHOLOGY REPORT

GALL BLADDER.

DIAGNOSIS

CHOLECYSTITIS AND CHOLELITHIASIS.

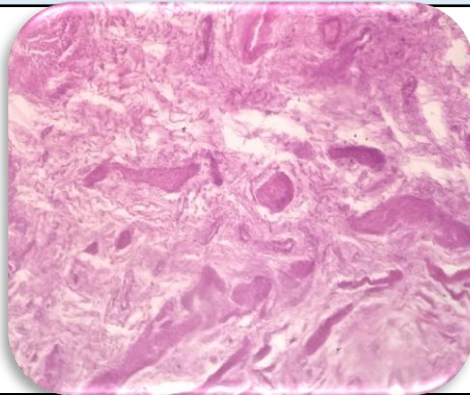

SPECIMEN

Gall Bladder.

GROSS

Received 6.5x3.2cm long gall bladder cut section shows stone.

Microscopy

1. Section examined shows ulcerative mucosa and rokitansky aschoff sinus with fibrocollagenous tissue.

Note : All biopsy specimen will be stored for 15 (fifteen) days, block and slides for 5 (five) years only from the time of receipt at the laboratory. No request, for any of the above, will be entertained after the due date.

Reference

- i) Rosai and Ackerman's Surgical Pathology.
- ii) Modern Surgical Pathology.

A handwritten signature in black ink, appearing to read 'Gulshan', written over a light blue rectangular background.

Gulshan Yadav, MD
Consultant Pathologist