

Patient Name	Mrs. MAGAN	Client Name	Gobind Hospital	Specimen Received	15/07/2018
Age/Sex	38/F		Gurgaon	Specimen Type	Tissue
Patient ID	011807150145	Client Code	MolQ1232CM	Collection Date	15/07/2018
Specimen ID	MOLQ/B-714-18	Ref. Doctor		Report Date	19/07/2018

SURGICAL PATHOLOGY REPORT
SEBACEOUS CYST (THIGH LEFT SIDE)

DIAGNOSIS

SEBACEOUS CYST

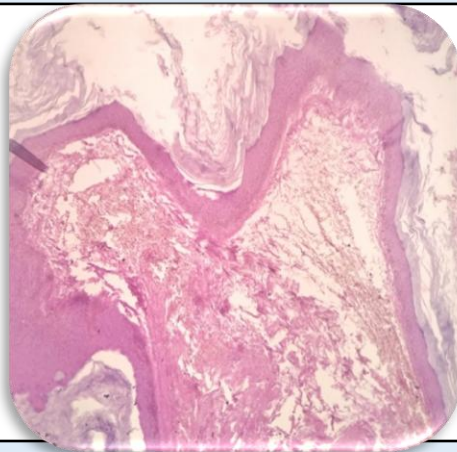

SPECIMEN

Upper left back

GROSS

Received 3.1 x 2.0 cm greyish white tissue piece with skin.

Microscopy

1. Section examined shows squamous epithelial lining with keratin flakes with fibro collagenous tissue.
2. No malignant and no granuloma seen.

Note : All biopsy specimen will be stored for 15 (fifteen)days, block and slides for 5(five) years only from the time of receipt at the laboratory. No request ,for any of the above ,will be entertained after the due date.

Reference

- i) Rosai and Ackerman's Surgical Pathology.
- ii) Modern Surgical Pathology.

Gulshan Yadav, MD
Consultant Pathologist