

Patient Name	Mrs. POSHA BEGUM	Client Name	A-One Collection Centre,	Specimen Received	16/07/2018
Age/Sex	38/F		Jammu & Kashmir	Specimen Type	Tissue
Patient ID	041807160048	Client Code	MolQ1767P	Collection Date	16/07/2018
Specimen ID	MOLQ/B-716-18	Ref. Doctor	HEALTH CREASCENT	Report Date	18/07/2018

SURGICAL PATHOLOGY REPORT

GALL BLADDER.

DIAGNOSIS

CHOLECYSTITIS AND CHOLELITHIASIS.

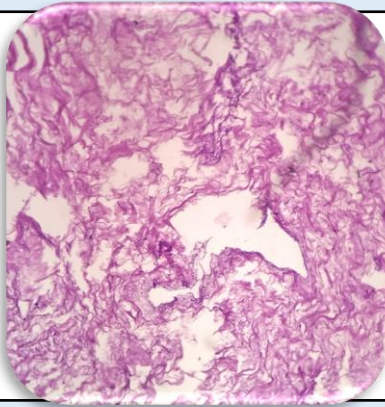

SPECIMEN

Gall Bladder.

GROSS

Received autolyzed 6.5 x 3.7 cm long gall bladder. Cut section shows stones.

Microscopy

1. Section examined shows ulcerative mucosa and Rokitansky-Aschoff sinuses with fibrocollagenous tissue.

Note : All biopsy specimen will be stored for 15 (fifteen) days, block and slides for 5 (five) years only from the time of receipt at the laboratory. No request, for any of the above, will be entertained after the due date.

Reference

- i) Rosai and Ackerman's Surgical Pathology.
- ii) Modern Surgical Pathology.

Gulshan Yadav, MD
Consultant Pathologist