

<b>Patient Name</b>	<b>Mr. DARENDER YADAV</b>	<b>Client Name</b>	Kaushik Laboratory	<b>Specimen Received</b>	15/07/2018
<b>Age/Sex</b>	28/M		(Ullawas)	<b>Specimen Type</b>	Tissue
<b>Patient ID</b>	011807150023	<b>Client Code</b>	MolQ1566P	<b>Collection Date</b>	15/07/2018
<b>Specimen ID</b>	MOLQ/B-712-18	<b>Ref. Doctor</b>		<b>Report Date</b>	18/07/2018

## SURGICAL PATHOLOGY REPORT

### LEFT UPPER BACK.

#### DIAGNOSIS

**LIPOMA**

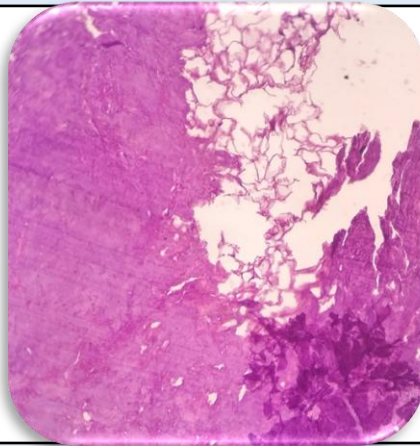

#### SPECIMEN

Upper left back

#### GROSS

Received 4.0 x 3.2 cm yellowish tissue piece.

#### Microscopy

1. Section examined shows mature adipose cells with fibrocollagenous tissue.
2. No granuloma seen.
3. No malignant cells seen.

**Note :** All biopsy specimen will be stored for 15 (fifteen) days, block and slides for 5 (five) years only from the time of receipt at the laboratory. No request ,for any of the above ,will be entertained after the due date.

#### Reference

- i) Rosai and Ackerman's Surgical Pathology.
- ii) Modern Surgical Pathology.

**Gulshan Yadav, MD**  
**Consultant Pathologist**