

<b>Patient Name</b>	Mr. MOHIT	<b>Client Name</b>	Path Star Diagnostic	<b>Specimen Received</b>	14/07/2018
<b>Age/Sex</b>	28/M			<b>Specimen Type</b>	Tissue
<b>Patient ID</b>	Path Star Diagnostic	<b>Client Code</b>	MOLQ1098CM	<b>Collection Date</b>	14/07/2018
<b>Specimen ID</b>	MOLQ/B-708-18	<b>Ref. Doctor</b>		<b>Report Date</b>	18/07/2018

**SURGICAL PATHOLOGY REPORT**  
**HEMORRHOIDS.**

**DIAGNOSIS**

**HEMORRHOIDS.**

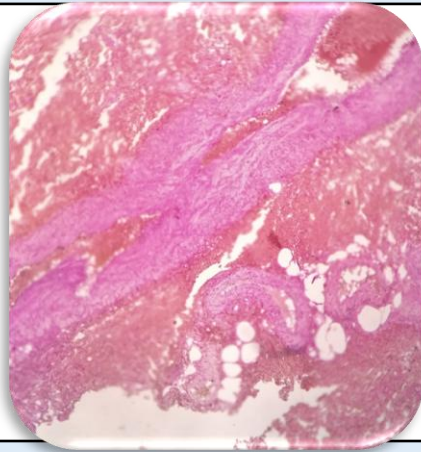

**SPECIMEN**  
Hemorrhoids

**GROSS**  
Received 6.0 x 2.1 cm greyish white tissue piece.

**Microscopy**

1. Section examined shows mucosal lining epithelium with sub mucosa and blood vessels.
2. No granuloma seen.
3. No malignant cells seen.

**Note :** All biopsy specimen will be stored for 15 (fifteen)days, block and slides for 5(five) years only from the time of receipt at the laboratory. No request ,for any of the above ,will be entertained after the due date.

**Reference**

- i) Rosai and Ackerman's Surgical Pathology.
- ii) Modern Surgical Pathology.

A handwritten signature in black ink, appearing to read 'Gulshan', written over a light blue rectangular background.

**Gulshan Yadav, MD**  
**Consultant Pathologist**