

Patient Name	Mrs. Seema	Client Name	Civil Hospital P	Specimen Received	13/07/2018
Age/Sex	32/F		Gurgaon	Specimen Type	Tissue
Patient ID	011807130217	Client Code	MolQ1681P	Collection Date	13/07/2018
Specimen ID	MOLQ/B-704-18	Ref. Doctor		Report Date	18/07/2018

SURGICAL PATHOLOGY REPORT

LEFT AXILLARY BREAST.

DIAGNOSIS

FIBROLIPOMA

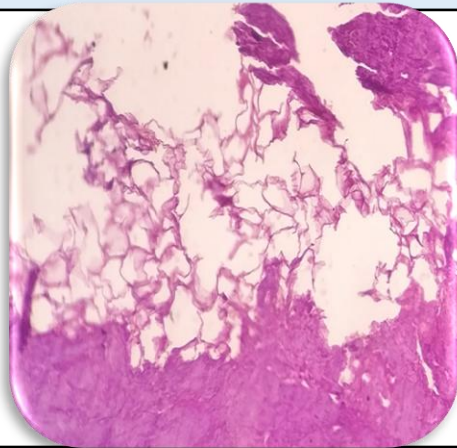

SPECIMEN

Left axillary breast.

GROSS

Received 5.0x6.0cm fibro fatty tissue pieces.

Microscopy

- Section examined shows mature adipose cells with fibrocollagenous tissue and blood vessels..

Note : All biopsy specimen will be stored for 15 (fifteen)days, block and slides for 5(five) years only from the time of receipt at the laboratory. No request ,for any of the above ,will be entertained after the due date.

Reference

- Rosai and Ackerman's Surgical Pathology.
- Modern Surgical Pathology.

Gulshan Yadav, MD
Consultant Pathologist