

Patient Name	Mrs. KHATIJA	Client Name	A-One Collection Centre,	Specimen Received	12/07/2018
Age/Sex	/F		Jammu & Kashmir	Specimen Type	Tissue
Patient ID	041807120023	Client Code	MolQ1767P	Collection Date	12/07/2018
Specimen ID	MOLQ/B-693-18	Ref. Doctor		Report Date	16/07/2018

SURGICAL PATHOLOGY REPORT

GALL BLADDER.

DIAGNOSIS

CHOLECYSTITIS AND CHOLELITHIASIS.

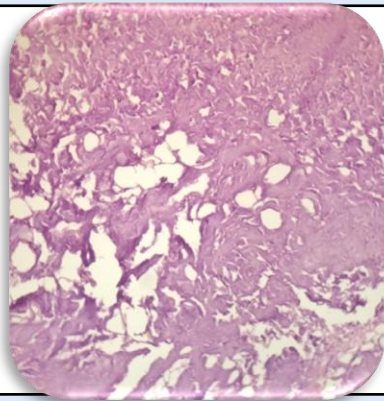

SPECIMEN

Gall Bladder.

GROSS

Received autolyzed 7.0 x 3.8 cm long gall bladder. Cut sections shows stones.

Microscopy

- Section examined shows ulcerative mucosa and rokitansky aschoff sinus with fibrocollagenous tissue.

Note : All biopsy specimen will be stored for 15 (fifteen)days, block and slides for 5(five) years only from the time of receipt at the laboratory. No request ,for any of the above ,will be entertained after the due date.

Reference

- Rosai and Ackerman's Surgical Pathology.
- Modern Surgical Pathology.

A handwritten signature in black ink, appearing to read 'Gulshan', written over a light blue rectangular background.

**Gulshan Yadav, MD
Consultant Pathologist**