

<b>Patient Name</b>	Mrs. AMEENA/GURAIZ	<b>Client Name</b>	A-One Collection Centre, Jammu & Kashmir	<b>Specimen Received</b>	06/07/2018
<b>Age/Sex</b>	45/F	<b>Client Code</b>	MolQ1767P	<b>Specimen Type</b>	Tissue
<b>Patient ID</b>	041807050027	<b>Ref. Doctor</b>		<b>Collection Date</b>	06/07/2018
<b>Specimen ID</b>	MOLQ/B-667/18			<b>Report Date</b>	14/07/2018

## SURGICAL PATHOLOGY REPORT

### AUTOLYZED TISSUE, UTERUS WITH CERVIX

#### DIAGNOSIS

**CHRONIC CERVICITIS WITH ENDOMETIRAL POLYP.**

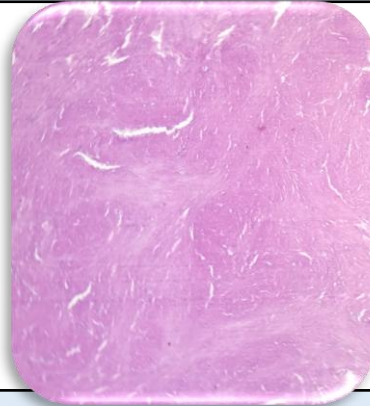

#### SPECIMEN

Uterus with Cervix

#### GROSS

Received 10.5 x 4.3 uterus with cervix with endometrial polyp 3.0 x 3.0 cms, ovary size: 3.0 x 3.0 cm, other ovary size: 3.0 x 3.0 cms.

#### Microscopy

Section examined shows

- A) Endometrial polyp shows endometrial glands.
- B) Endometrium shows proliferative phase.  
Myometrium shows Adenomyosis.  
Cervix shows mononuclear inflammatory cells.
- C) Ovary and tube unremarkable.
- D) Other ovary shows simple cyst and tube unremarkable.

**Note :** All biopsy specimen will be stored for 15 (fifteen)days, block and slides for 5(five) years only from the time of receipt at the laboratory. No request ,for any of the above ,will be entertained after the due date.

#### Reference

- i) Rosai and Ackerman's Surgical Pathology.
- ii) Modern Surgical Pathology.

**Gulshan Yadav, MD**  
Consultant Pathologist