

Patient Name	Master. ANSUL	Client Name	Civil Hospital-P Gurgaon	Specimen Received	13/07/2018
Age/Sex	11/M	Client Code	MolQ1681P	Specimen Type	Tissue
Patient ID	011807130294	Ref. Doctor		Collection Date	13/07/2018
Specimen ID	MOLQ/B-706/18			Report Date	17/07/2018

SURGICAL PATHOLOGY REPORT

APPENDIX.

DIAGNOSIS

ACUTE APPENDICITIS.

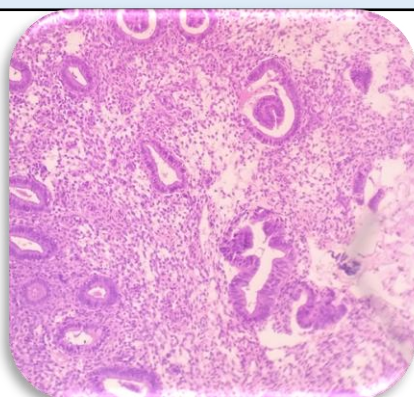

SPECIMEN

Appendix.

GROSS

Received 6.5x1.9cm greyish white tissue piece.

Microscopy

1. Section examined shows lymphoid follicles with ulcerative mucosa.
2. Deeper tissue shows inflammatory cells.

Note : All biopsy specimen will be stored for 15 (fifteen) days, block and slides for 5 (five) years only from the time of receipt at the laboratory. No request, for any of the above, will be entertained after the due date.

Reference

- i) Rosai and Ackerman's Surgical Pathology.
- ii) Modern Surgical Pathology.

Gulshan Yadav, MD
Consultant Pathologist