

<b>Patient Name</b>	Mrs. SAHIDAN	<b>Client Name</b>	Nisha Diagnostic Centre	<b>Specimen Received</b>	13/07/2018
<b>Age/Sex</b>	42/F		Tauru	<b>Specimen Type</b>	Tissue
<b>Patient ID</b>	011807130219	<b>Client Code</b>	MolQ1588P	<b>Collection Date</b>	13/07/2018
<b>Specimen ID</b>	MOLQ/B-705-18	<b>Ref. Doctor</b>		<b>Report Date</b>	16/07/2018

**SURGICAL PATHOLOGY REPORT**

**UTERUS**

**DIAGNOSIS**

**LEIOMYOMA.**

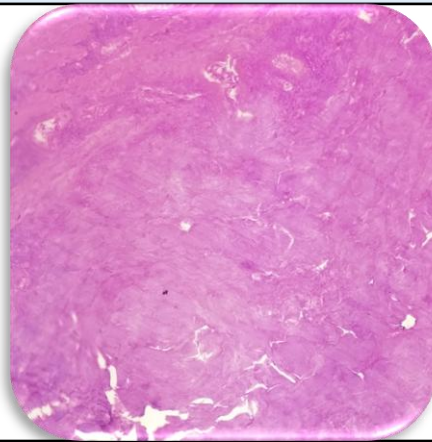

**SPECIMEN**

Uterus

**GROSS**

Received 3.0x4.0cm greyish white tissue piece received.

**Microscopy**

1. Section examined shows interlacing muscle bundles with mucoid material.

**Note :** All biopsy specimen will be stored for 15 (fifteen)days, block and slides for 5(five) years only from the time of receipt at the laboratory. No request ,for any of the above ,will be entertained after the due date.

**Reference**

- i) Rosai and Ackerman's Surgical Pathology.
- ii) Modern Surgical Pathology.

**Gulshan Yadav, MD  
Consultant Pathologist**