

<b>Patient Name</b>	Mrs. ANNU ARORA	<b>Client Name</b>	Chiranjeev Path Lab	<b>Specimen Received</b>	11/07/2018
<b>Age/Sex</b>	26/F	<b>Client Code</b>	MOLQ1019P	<b>Specimen Type</b>	Tissue
<b>Patient ID</b>	011807110084	<b>Ref. Doctor</b>		<b>Collection Date</b>	10/07/2018
<b>Specimen ID</b>	MOLQ/B-689-18			<b>Report Date</b>	16/07/2018

## SURGICAL PATHOLOGY REPORT

### UTERINE FIBROID

#### DIAGNOSIS

**LEIOMYOMA**

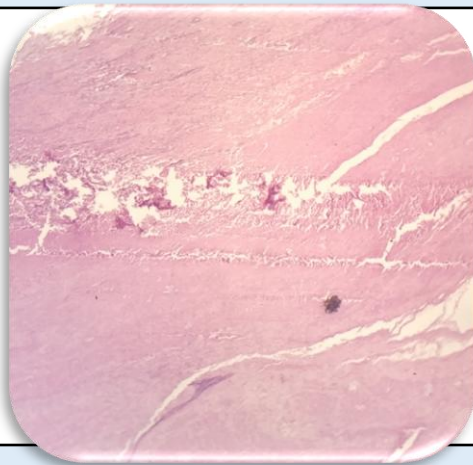

#### SPECIMEN

Uterine Fibroid

#### GROSS

Received 5.0x6.2cm long greyish white tissue piece well capsulated .

#### Microscopy

1. Section examined shows interlacing muscle bundled with blood vessel .
2. No malignant cell seen.

**Note :** All biopsy specimen will be stored for 15 (fifteen)days, block and slides for 5(five) years only from the time of receipt at the laboratory. No request ,for any of the above ,will be entertained after the due date.

#### Reference

- i) Rosai and Ackerman's Surgical Pathology.
- ii) Modern Surgical Pathology.

**Gulshan Yadav, MD**  
**Consultant Pathologist**