

Patient Name	Mrs. SHANTI	Client Name	Prime Diagnostic Centre	Specimen Received	10/07/2018
Age/Sex	65/F		Gurgaon	Specimen Type	Tissue
Patient ID	011807100363	Client Code	MolQ1491P	Collection Date	10/07/2018
Specimen ID	MOLQ/B-687-18	Ref. Doctor		Report Date	14/07/2018

SURGICAL PATHOLOGY REPORT

CYST BACK.

DIAGNOSIS

KERATIGENOUS CYST.

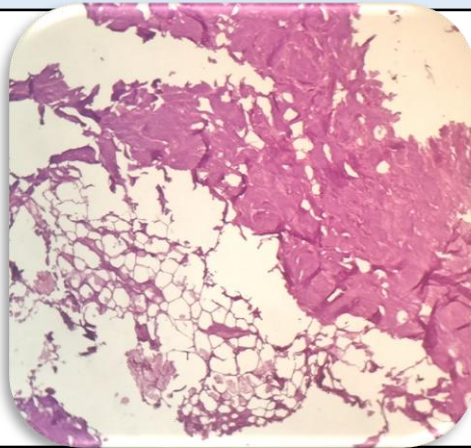

SPECIMEN

Cyst Back

GROSS

Received 3.0 x 2.0 cm greyish white tissue piece.
Cut section shows necrotic material.

Microscopy

1. Section examined shows squamous epithelial lining with keratin flakes, hyperkeratosis.
2. No granuloma seen.
3. No malignant cells seen.

Note : All biopsy specimen will be stored for 15 (fifteen) days, block and slides for 5 (five) years only from the time of receipt at the laboratory. No request, for any of the above, will be entertained after the due date.

Reference

- i) Rosai and Ackerman's Surgical Pathology.
- ii) Modern Surgical Pathology.

Gulshan Yadav, MD
Consultant Pathologist