

Patient Name	Mr. KRISHAN	Client Name	Shri Balaji Multispeciality	Specimen Received	10/07/2018
Age/Sex	38/M		Hospital-Gurgaon	Specimen Type	Tissue
Patient ID	011807100024	Client Code	MolQ1269CM	Collection Date	10/07/2018
Specimen ID	MOLQ/B-685-18	Ref. Doctor		Report Date	16/07/2018

SURGICAL PATHOLOGY REPORT

BACK.

DIAGNOSIS

BENIGN MESENCHYMAL LESION.

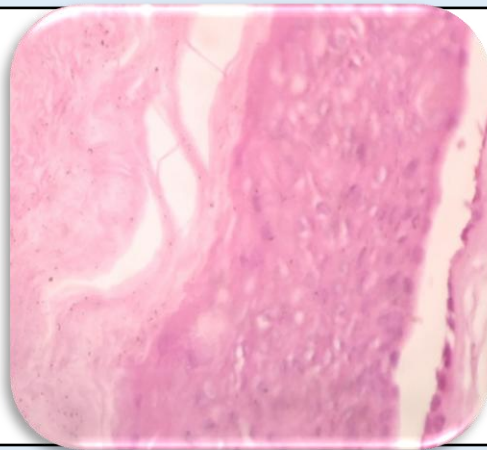

SPECIMEN

Back

GROSS

Received 3.0x2.5cm greyish white tissue piece.

Microscopy

1. Section examined shows fibrocollagenous tissue, nerve bundles, blood vessel, mature adipose cells.
2. Stroma shows mononuclear inflammatory cells.
3. No malignant and no granuloma seen.

Note : All biopsy specimen will be stored for 15 (fifteen)days, block and slides for 5(five) years only from the time of receipt at the laboratory. No request ,for any of the above ,will be entertained after the due date.

Reference

- i) Rosai and Ackerman's Surgical Pathology.
- ii) Modern Surgical Pathology.

Gulshan Yadav, MD
Consultant Pathologist