

Patient Name	Mr. AMIT	Client Name	Shri Balaji Multispeciality Hospital-Gurgaon	Specimen Received	09/07/2018
Age/Sex	27/M	Client Code	MolQ1269CM	Specimen Type	Tissue
Patient ID	011807090200	Ref. Doctor		Collection Date	09/07/2018
Specimen ID	MOLQ/B-681-18			Report Date	12/07/2018

SURGICAL PATHOLOGY REPORT

HEAD CYST.

DIAGNOSIS

BENIGN MESENCHYMAL LESION.

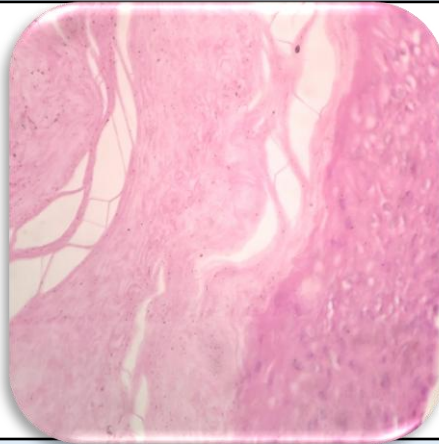

SPECIMEN

Head Cyst.

GROSS

Received 1.0 x 1.0 cm greyish white tissue piece.

Microscopy

1. Section examined shows Squamous epithelial lining with round to oval nucleus.
2. Deeper tissue shows fibro collagenous tissue and blood vessels.
3. No granuloma seen.
4. No malignant cells seen.

Note : All biopsy specimen will be stored for 15 (fifteen)days, block and slides for 5(five) years only from the time of receipt at the laboratory. No request ,for any of the above ,will be entertained after the due date.

Reference

- i) Rosai and Ackerman's Surgical Pathology.
- ii) Modern Surgical Pathology.

Gulshan Yadav, MD
Consultant Pathologist