

Patient Name	Mrs. DANISHTA	Client Name	A-One Collection Centre, Jammu & Kashmir	Specimen Received	07/07/2018
Age/Sex	22/M	Client Code	MolQ1767P	Specimen Type	Tissue
Patient ID	041807070034	Ref. Doctor		Collection Date	07/07/2018
Specimen ID	MOLQ/B-670/18			Report Date	11/07/2018

SURGICAL PATHOLOGY REPORT

GALL BLADDER.

DIAGNOSIS

CHOLECYSTITIS AND CHOLELITHIASIS.

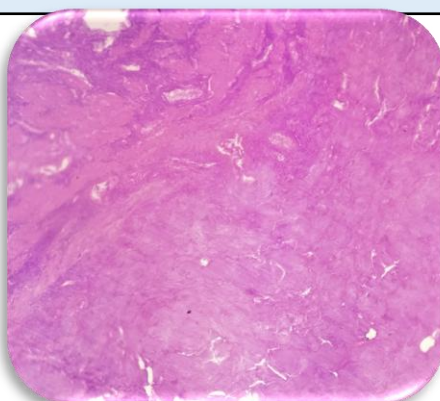

SPECIMEN

Gall Bladder.

GROSS

Received 5.8 x 2.9 cms long gall bladder. Cut section shows tiny stone.

Microscopy

1. Section examined shows ulcerative mucosa and Rokitansky-Aschoff sinuses with fibrocollagenous tissue.

Note : All biopsy specimen will be stored for 15 (fifteen) days, block and slides for 5 (five) years only from the time of receipt at the laboratory. No request, for any of the above, will be entertained after the due date.

Reference

- i) Rosai and Ackerman's Surgical Pathology.
- ii) Modern Surgical Pathology.

A handwritten signature in black ink, appearing to read 'Gulshan', written over a light blue rectangular background.

Gulshan Yadav, MD
Consultant Pathologist