

Patient Name	Mrs. SADAF/ONA	Client Name	A-One Collection Centre,	Specimen Received	07/07/2018
Age/Sex	23/F		Jammu & Kashmir	Specimen Type	Tissue
Patient ID	041807050026	Client Code	MolQ1767P	Collection Date	07/07/2018
Specimen ID	MOLQ/B-666/18	Ref. Doctor		Report Date	11/07/2018

SURGICAL PATHOLOGY REPORT

RIGHT ADNEXAL MULTILOCULATED CYST.

DIAGNOSIS

ENDOMETRIOTIC CYST.

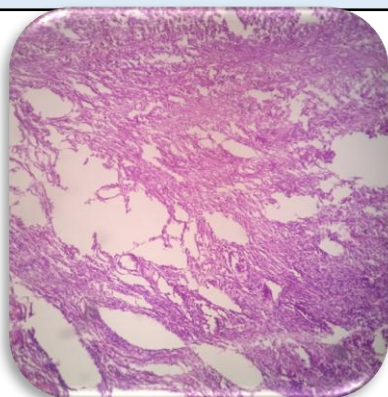

SPECIMEN

Right adnexal multiloculated cyst.

GROSS

Received 7.0 x 6.8 cm greyish white tissue piece. Cut section shows multiloculated cyst with blood clots.

Microscopy

- Section examined shows ovarian tissue with fibro collagenous tissue, RBCs, hemosiderin laden macrophages.
- No malignant cells seen.

Note : All biopsy specimen will be stored for 15 (fifteen)days, block and slides for 5(five) years only from the time of receipt at the laboratory. No request ,for any of the above ,will be entertained after the due date.

Reference

- Rosai and Ackerman's Surgical Pathology.
- Modern Surgical Pathology.

Gulshan Yadav, MD
Consultant Pathologist