

Patient Name	Mrs. SHASHI	Client Name	Civil Hospital P, Gurgaon.	Specimen Received	07/07/2018
Age/Sex	30/F	Client Code	MolQ1681P	Specimen Type	Tissue
Patient ID	011807070284	Ref. Doctor		Collection Date	07/07/2018
Specimen ID	MOLQ/B-675-18			Report Date	11/07/2018

SURGICAL PATHOLOGY REPORT

CYST.

DIAGNOSIS

INFECTIVE CYSTIC LESION.

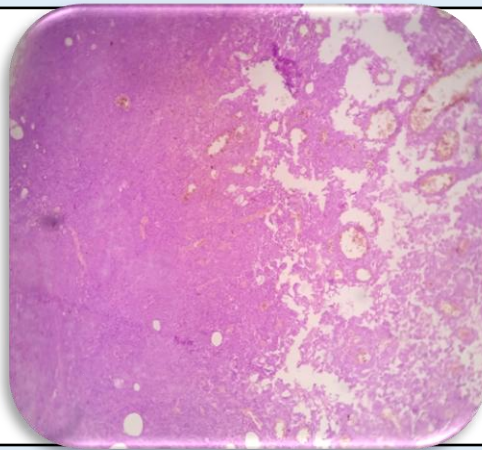

SPECIMEN

Cyst.

GROSS

Received 4.0 x 2.0 cm greyish white tissue piece with skin attached.

Microscopy

1. Section examined shows fibro collagenous tissue, blood vessels with large number of inflammatory cells, cystic macrophages.
2. No granuloma seen.
3. No malignant cells seen.

Note : All biopsy specimen will be stored for 15 (fifteen)days, block and slides for 5(five) years only from the time of receipt at the laboratory. No request ,for any of the above ,will be entertained after the due date.

Reference

- i) Rosai and Ackerman's Surgical Pathology.
- ii) Modern Surgical Pathology.

Gulshan Yadav, MD
Consultant Pathologist