

| | | | | | |
|---------------------|---------------|--------------------|-------------------------|--------------------------|------------|
| Patient Name | Mrs. SAVITRI | Client Name | Nisha Diagnostic Centre | Specimen Received | 07/07/2018 |
| Age/Sex | 31/F | Client Code | MolQ1588P | Specimen Type | Tissue |
| Patient ID | 011807070208 | Ref. Doctor | | Collection Date | 07/07/2018 |
| Specimen ID | MOLQ/B-673/18 | | | Report Date | 11/07/2018 |

SURGICAL PATHOLOGY REPORT

UTERUS.

DIAGNOSIS

LEIOMYOMA.

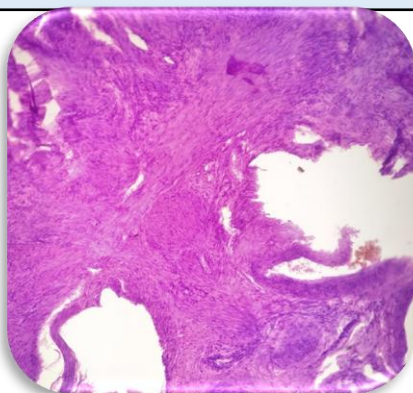

SPECIMEN

Uterus.

GROSS

Received autolyzed tissue 3.0 x 2.0 cm greyish white tissue piece.

Microscopy

- Section examined shows interlacing muscle bundles and blood vessels.

Note : All biopsy specimen will be stored for 15 (fifteen) days, block and slides for 5 (five) years only from the time of receipt at the laboratory. No request, for any of the above, will be entertained after the due date.

Reference

- Rosai and Ackerman's Surgical Pathology.
- Modern Surgical Pathology.

Gulshan Yadav, MD
Consultant Pathologist