

Patient Name	Mrs. MEENA	Client Name	Chiranjeev Path Lab	Specimen Received	05/07/2018
Age/Sex	38/F	Client Code	MOLQ1019P	Specimen Type	Tissue
Patient ID	011807050227	Ref. Doctor		Collection Date	05/07/2018
Specimen ID	MOLQ/B-652/18			Report Date	09/07/2018

SURGICAL PATHOLOGY REPORT

UTERUS.

DIAGNOSIS

CHRONIC CERVICITIS.

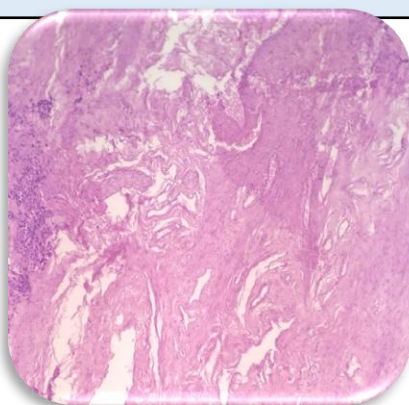

SPECIMEN

Uterus .

GROSS

Received 10.0 x 4.2cm long uterus with cervix.

Microscopy

Section examined shows

- a) Endometrium shows proliferative phase.
- b) Myometrium shows muscle bundles.
- c) Cervix shows mononuclear inflammatory cell.

Note : All biopsy specimen will be stored for 15 (fifteen)days, block and slides for 5(five) years only from the time of receipt at the laboratory. No request ,for any of the above ,will be entertained after the due date.

Reference

- i) Rosai and Ackerman's Surgical Pathology.
- ii) Modern Surgical Pathology.

Gulshan Yadav, MD
Consultant Pathologist